Article 6



Images in clinical medicine



Supernumerary nostril: a rare congenital nasal deformity

Dawood Shehzad, DAbdul Mutaal

Corresponding author: Dawood Shehzad, Department of Internal Medicine, Holy Family Hospital, Rawalpindi, Pakistan. daud.shehzad@usd.edu

Received: 16 Oct 2023 - Accepted: 05 Nov 2023 - Published: 08 Dec 2023

Keywords: Plastic surgery, supernumerary nostril, facial reconstruction

Copyright: Dawood Shehzad et al. PAMJ Clinical Medicine (ISSN: 2707-2797). This is an Open Access article distributed under the terms of the Creative Commons Attribution International 4.0 License (https://creativecommons.org/licenses/by/4.0/), which permits unrestricted use, distribution, and reproduction in any medium, provided the original work is properly cited.

Cite this article: Dawood Shehzad et al. Supernumerary nostril: a rare congenital nasal deformity. PAMJ Clinical Medicine. 2023;13(33). 10.11604/pamj-cm.2023.13.33.41972

Available online at: https://www.clinical-medicine.panafrican-med-journal.com//content/article/13/33/full

Supernumerary nostril: a rare congenital nasal deformity

Dawood Shehzad^{1,8}, Abdul Mutaal²

¹Department of Internal Medicine, Holy Family Hospital, Rawalpindi, Pakistan, ²Department of Plastic and Reconstructive Surgery, Holy Family Hospital, Rawalpindi, Pakistan

Corresponding author

Dawood Shehzad, Department of Internal Medicine, Holy Family Hospital, Rawalpindi, Pakistan

Image in medicine

Supernumerary nostril is a rare congenital abnormality resulting from atypical embryological development. It can occur solely or can be associated with other congenital malformations. It is exceedingly rare, with only a handful of cases reported in the literature. It often leads to a narrow cavity at the end, which opens into a nearby nasal cavity or can end blindly after a short length. A good reconstructive outcome depends on an early diagnosis and surgical treatment of the patient. We present a case of a 3-year-old child, brought in by his parents in Outpatient Department (OPD) of Plastic Surgery Department, Holy Family Hospital, Pakistan, with a complaint of the presence of an extra nostril in their

Article 6



child since birth. On examination, an accessory/supernumerary nostril was arising from the upper lateral aspect of the left nasal cavity. This was associated with hypoplasia of the left nasal cavity. No other congenital abnormalities were observed from the physical examination.

Surgery is the only curative modality known and should be done early to obtain better reconstructive outcomes. The complete tract of accessory nostril was excised circumferentially, and the overlying skin was sutured. The patient had a good functional and cosmetic outcome.

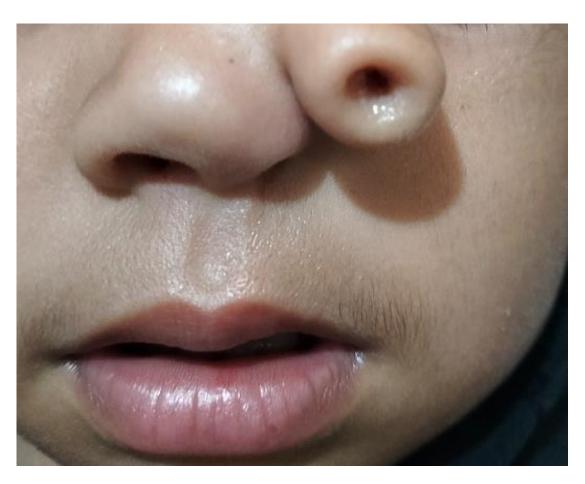

Figure 1: supernumerary nostril