

Images in clinical medicine



Mirror aneurysm

Mbaye Thiam, Yakhya Cisse

Corresponding author: Mbaye Thiam, Medical Imaging Department, National University Hospital Center of Fann, Dakar, Senegal. mbayesmail@gmail.com

Received: 07 Oct 2020 - **Accepted:** 02 Nov 2020 - **Published:** 03 Nov 2020

Keywords: Hemorrhage, mirror aneurysm

Copyright: Mbaye Thiam et al. PAMJ Clinical Medicine (ISSN: 2707-2797). This is an Open Access article distributed under the terms of the Creative Commons Attribution International 4.0 License (<https://creativecommons.org/licenses/by/4.0/>), which permits unrestricted use, distribution, and reproduction in any medium, provided the original work is properly cited.

Cite this article: Mbaye Thiam et al. Mirror aneurysm. PAMJ Clinical Medicine. 2020;4(77). 10.11604/pamj-cm.2020.4.77.26411

Available online at: <https://www.clinical-medicine.panafrican-med-journal.com/content/article/4/77/full>

Mirror aneurysm

Mbaye Thiam^{1,&}, Yakhya Cisse²

¹Medical Imaging Department, National University Hospital Center of Fann, Dakar, Senegal,

²Neurosurgery Department, National University Hospital Center of Fann, Dakar, Senegal

&Corresponding author

Mbaye Thiam, Medical Imaging Department, National University Hospital Center of Fann, Dakar, Senegal

Image in medicine

We report the case of a 47 year old man presenting to the emergency room for intense acute headache associated with meningeal syndrome. The cerebral angioscan performed had shown two mirror aneurysms localized at the bifurcations of the Sylvian arteries with meningeal hemorrhage and left frontal hematoma. Intracranial arterial aneurysms may be associated, hence the need to systematically search for other locations in case of intracranial aneurysm.

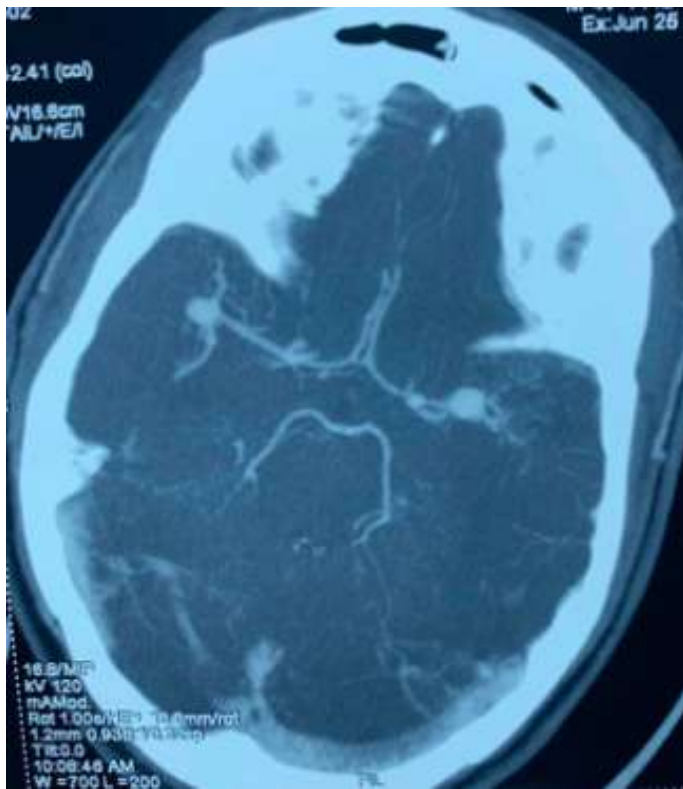

Figure 1: cerebral angioscan showing a mirror aneurysm